

Clinical outcomes of scaphoid nonunions treated with 1,2 intercompartmental suprapretinacular artery pedicled vascularized bone graft and compression screw

Okan Aslanturk, Emre Ergen, Metehan Ozen, Kadir Ertem

*Inonu University Faculty of Medicine, Department of Orthopedics and Traumatology, Malatya Turkey
Kovancilar State Hospital, 1 Department of Orthopedics and Traumatology, Elazığ, Turkey
Malatya State Hospital, Department of Orthopedics and Traumatology, Malatya Turkey*

Received 13 September 2016; Accepted 09 January 2016
Available online 12.01.2017 with doi: 10.5455/medscience.2017.06.8585

Abstract

Scaphoid fractures are the most common fracture of the carpal bones and account for 60% carpal injuries. Nonunion may occur in 5-12% of scaphoid fractures. Aim of this study is to present result of scaphoid nonunion treated with 1-2 intercompartmental pedicled artery bone graft and cannulated screw in our clinic. Between 2009-2012, 19 scaphoid nonunions (18 males, 1 female) were treated with 1-2 intercompartmental pedicled artery bone graft and cannulated screw. The average age of patients were 31,2 (range 12-47 years). The average time from initial injury to operation was 40.8 months (range 8 months -20 years). All scaphoid nonunions healed with union at an average of 9,4 weeks(range 6-12 weeks) after surgery. The average Mayo score of patients were 76,6 (range-25-100). We determined that treatment with 1-2 intercompartmental pedicled artery bone graft and cannulated screw is good option in scaphoid nonunions regardless of avascular necrosis.

Keywords: Scaphoid nonunion, pedicled vascularized bone graft, compression screw

Introduction

Scaphoid fractures are the most common fracture of carpal bones; account for more than %60 of all carpal fractures and %11 of all hand fractures [1]. Scaphoid nonunion occurs in %5 to %12 of all scaphoid fractures [2,3]. The primary risk factor for nonunion of the scaphoid is displacement/instability, but delayed or missed diagnosis, inadequate treatment, fracture location, and blood supply are also risk factors [4]. Nonunion of scaphoid fractures can cause scaphoid nonunion advanced collapse(SNAC), which can lead degenerative osteoarthritic changes of the wrist [5].

There are different treatment options for scaphoid nonunion, including percutaneous fixation, open reduction and internal fixation with vascularized or nonvascularized bone grafts. The 1,2-intercompartmental suprapretinacular artery(1,2-IC-SRA) vascularized bone grafting was described by Zaidenberg et al in 1991 [6]. They reported %100 union rate. Other authors reported union rates range from %27 to %100 [6-10]. In this article, we aimed to report our clinical results in scaphoid fractures treated with 1,2- IC-SRA vascularized bone graft between 2009 and 2012.

Materials and Methods

A retrospective search was performed on all medical records of patients with diagnosis of scaphoid nonunion and treated with 1,2-IC-SRA vascularized bone graft in our clinic. Between January 2009 and March 2012. Consent forms had been taken preoperatively in all cases. All patients informed about vascularized graft would be taken from distal radius. 19 patients (18 males, 1 female) of scaphoid nonunion treated with a 1,2-IC-SRA vascularized graft. One patient was excluded because of lost to follow up. The mean age of patients was 31,2 (range 12-47) years. Mechanism of injury was sport injury in 17 patients, traffic accident in one patient. Dominant hand was affected in ten patients. Nine patients had right scaphoid fracture and nine had left scaphoid fracture. All patients presented with wrist pain to our outpatient clinic and had no prior surgery. All patients had scaphoid fractures more than six months. The diagnosis of scaphoid nonunion was made on plain radiographic assessment. We didn't especially investigated for avascular necrosis (AVN) preoperatively. The delay between initial trauma and operation was 40,8 months(range 8 months to 20 years).

The operation was performed by same experienced hand surgeon. We used surgical technique described by Zaidenberg et al [6]. We used a curvilinear dorsoradial approach, centered the space between first and second extensor tunnels. Dorsal sensory branches of radial nerve identified and protected. The extensor retinaculum

*Corresponding Author: Okan Aslanturk, Inonu University Faculty of Medicine, Department of Orthopedics and Traumatology, Malatya, Turkey
E-mail: okaslanturk@hotmail.com

divided. Extensor pollicis brevis and abductor pollicis longus are retracted palmarly and extensor carpi radialis brevis and longus tendons retracted ulnarly. The 1,2 IC-SRA is identified overlying distal radius. Then, scaphoid fracture site is visualized and sclerotic bone ends are freshened with a burr drill until healthy bleeding bone

seen(Fig. 1b). The required bone graft was harvested with a thin chisel. The pedicle dissected to its origin and with rotation of pedicle the graft is transferred into recipient site(Fig. 1a-1c). Fixation was achieved with a cannulated headless compression screw(standard Acutrak® screw)(Fig. 1d).

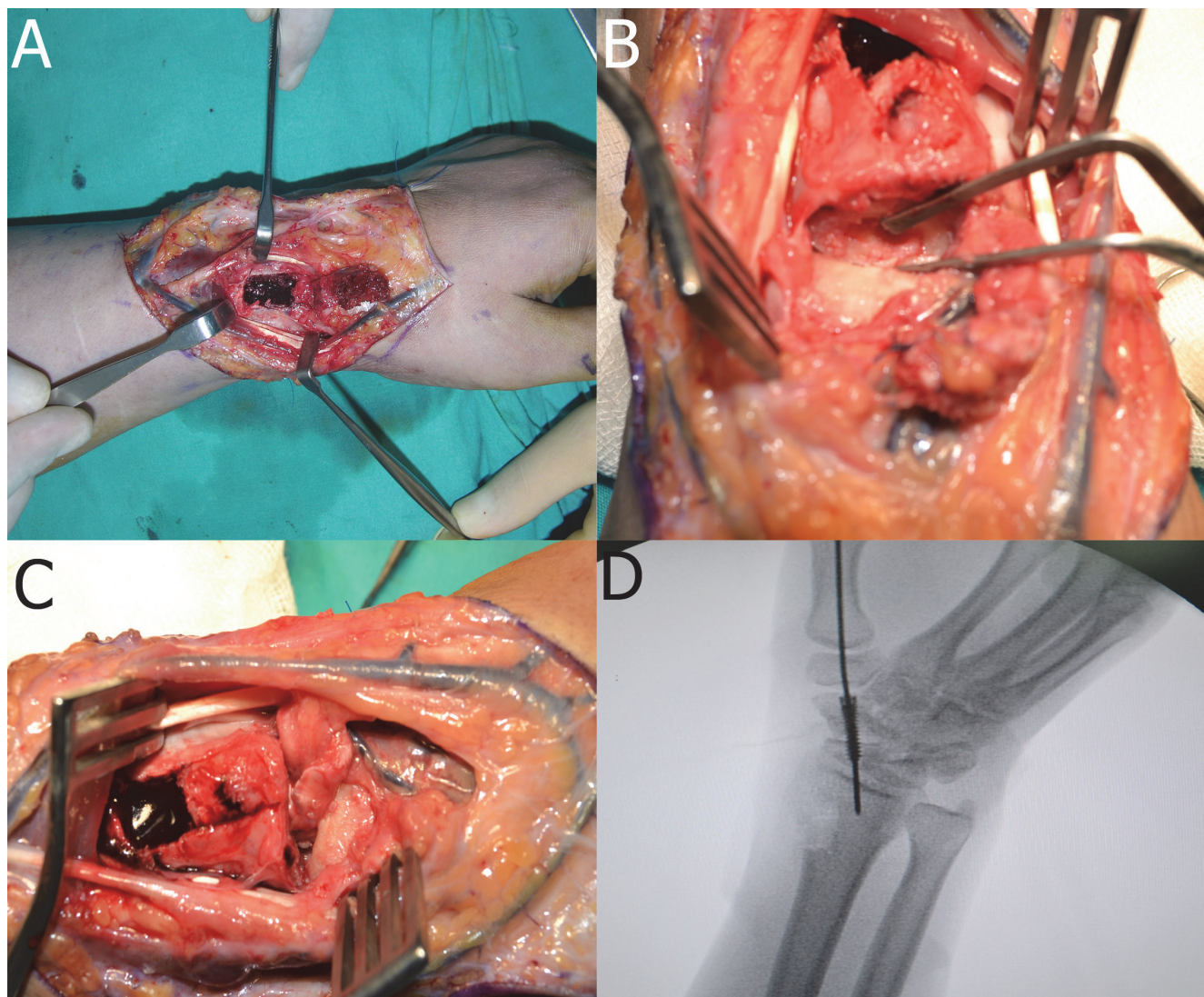

Fig 1a. Harvested 1,2 IC-SRA pedicled graft, **Fig.1b.** Preparation of nonunion site for grafting **Fig 1c.** Pedicled graft is transferred into recipient site. **Fig 1d.** Fixation of graft with screw.

Postoperatively, all patients were placed into thumb free short arm splint for 6 weeks. Radiological examinations were performed at 4,8,12 and at the latest follow up. Outcome scoring was performed at the end of follow up period by Mayo Wrist Score[11].

Results

Fracture union was achieved in all patients in a mean 9,4 (range 8-12) weeks. The criteria for fracture union was bridging trabeculae crossing the fracture side on plain

radiographs or on computed tomography(CT)if plain radiograph was suspicious for union. The mean Mayo Wrist Score was 76,6(25-100). All patients returned their previous occupations. No wound complication(e.g. infection) was seen.

Discussion

The ideal treatment for scaphoid nonunion is still unsolved and controversial. Despite optimal treatment in scaphoid fractures, nonunion and malunion may occur [2,3]. Despite,

we did not see any SNAC in our series even patient with 20 years history, scaphoid nonunion could cause radiocarpal arthrosis [5], so early diagnosis and treatment is essential. Since described by Zaidenberg in 1991, the vascularized bone graft based on 1,2-IC-SRA was used for scaphoid nonunion by many authors and union rates range from 27% to 100% (Table 1). In our series, we had %100 union at 18 patients.

Table 1. Results of 1,2-IC-SRA for treatment of scaphoid nonunion

Authors	Number of patients	Union Rate(%)	Time to Union	Year
Zaidenberg et al. ⁶	11	100	6,2 weeks	1991
Boyer et al. ¹²	10	60	18,4 weeks	1998
Uerpaiojkit et al. ¹³	10	100	6,5 weeks	2000
Malizos et al. ¹⁴	22	100	6-12 weeks	2001
Steinmann et al. ¹⁵	14	100	11,1 weeks	2002
Tsai et al. ⁷	5	100	<18 weeks	2002
Straw et al. ⁸	22	27	-	2002
Chang et al. ¹⁶	48	70,8	15,6 weeks	2006
Waitayawinyu al. ¹⁷	30	93	5,1 months	2009
Ong et al. ¹⁸	13	77	152 days	2011
Our series	19	100	9,4 weeks	

Other authors reported good results with other vascularized bone bone grafts [19-25]. In these series union rates were between 80% and 100%. In some of these techniques, surgical time is longer than technique we chose due necessity of arterial anastomosis of free vascularized grafts [25,28]. Nonvascularized bone grafts have been also used for treatment of scaphoid nonunions [26-28]. Union rate was 80% to 90%. Braga-Silva et al. compared vascularized and nonvascularized bone graft treatment for scaphoid nonunion and found similar results functionally [29]. Union rate was 100% in non vascularized group, they had 3 nonunions in vascularized group. They had associated these nonunions with technical difficulties.

In treatment of scafoid nonunions, different types of fixation were used (e.g; K-wires or screws or both). Type of fixation did not show difference in union rate in series of Straw et al [8]. In their series, they had %27 union rate, this could be explained by their removal of K-wire regardless of union at 8 weeks. In a cadaveric study, Panchal et al. found better results in terms of strenght of stability and stiffness in screw fixation group than K-wire group [30]. Screws also had advantage of achieving interfragmentary compression. Compression in fracture site has been shown to enhance healing [31]. In an other biomechanical study, Dodds et al. reported no statically significant difference in stability between screw fixation and both screw and K-wire fixation [32].

There is some limitations in our study. First; our study is a retrospective study with limited sample size. Second; we did not classify type of fracture.

In conclusion; we think the vascularized bone graft based on 1,2-IC-SRA for treatment of scaphoid nonunion is a good option and have excellent results. We recommend this procedure for good selected patients with scaphoid nonunion.

Acknowledgements

All of authors declared no conflict interest

References

1. Hove LM. Epidemiology of scaphoid fractures in Bergen, Norway. *Scand J Plast Reconstr Surg Hand Surg.* 1999;33(4):423-6.
2. Larsen CF, Brøndum V, Skov O. Epidemiology of scaphoid fractures in Odense, Denmark. *Acta Orthop Scand.* 1992;63(2):216-8.
3. Filan SL, Herbert TJ. Herbert screw fixation of scaphoid fractures. *J Bone Joint Surg Br.* 1996;78:519-29.
4. Geert A. Buijze, Lidewij Ochtman, David Ring. *J Hand Surg.* 2012;37(5):1095-100.
5. Kawamura K, Chung KC. Treatment of scaphoid fractures and nonunions. *J Hand Surg.* 2008;33(6):988-97.
6. Zaidenberg C, Siebert JW, Angrigiani C. A new vascularized bone graft for scaphoid nonunion. *J Hand Surg Am.* 1991;16(3):474-8.
7. Tsai TT, Chao EK, Tu YK, Chen ACY, Lee MSS, Ueng SW-N. Management of scaphoid nonunion with avascular necrosis using 1, 2 intercompartmental suprarretinacular arterial bone grafts. *Chang Gung Med J.* 2002;25(5):321-8.
8. Straw RG, Davis TRC, Dias JJ. Scaphoid nonunion: treatment with a pedicled vascularized bone graft based on the 1,2 intercompartmental suprarretinacular branch of the radial artery. *J Hand Surg Br.* 2002;27(5):413-6.
9. Hankins CL, Budoff JE. Analysis of wrist motion following vascularized bone graft to the proximal scaphoid. *J Hand Surg Am.* 2011;36(4):583-6.
10. Malizos KN, Dailiana ZH, Kirou M, Vragalas V, Xenakis TA, Soucacos PN. Longstanding nonunions of scaphoid fractures with bone loss: successful reconstruction with vascularized bone grafts. *J Hand Surg.* 2001;26(4):330-4.
11. Amadio PC, Berquist TH, Smith DK, Ilstrup DM, Cooney WP 3rd, Linscheid RL. Scaphoid malunion. *J Hand Surg Am.* 1989;14(4):679-87.
12. Boyer MI, von Schroeder HP, Axelrod TS. Scaphoid nonunion with avascular necrosis of the proximal pole: treatment with a vascularized bone graft from the dorsum of the distal radius. *J Hand Surg.* 1998;23(5):686-90.
13. Uerpaiojkit C, Leechavengvongs S, Witoonchart K. Primary vascularized distal radius bone graft for nonunion of the scaphoid. *J Hand Surg.* 2000;25(3):266-70.
14. Malizos KN, Dailiana ZH, Innocenti M, Mathoulin CL, Mattar R, Sauerbier M. Vascularized bone grafts for upper limb reconstruction: defects at the distal radius, wrist, and hand. *J Hand Surg Am.* 2010;35(10):1710-8.

15. Steinmann SP, Bishop AT, Berger RA. Use of 1,2 intercompartmental supraprepectoral artery as a vascularised pedicle bone graft for difficult scaphoid nonunion. *J. Hand Surg.* 2002;27(3):391-401.
16. Chang MA, Bishop AT, Moran SL, Shin AY. The outcomes and complications of 1,2 intercompartmental supraprepectoral artery pedicled vascularized bone grafting of scaphoid nonunions. *J. Hand Surg.* 2006;31(3):387-96.
17. Waitayawinyu T, McCallister MV, Katolik LI, Schlenker JD, Trumble TE. Outcome after vascularized bone grafting of scaphoid nonunions with avascular necrosis. *J Hand Surg.* 2009;34(3):387-94.
18. Ong HS, Tan G, Chew WYC. Treatment of scaphoid non-union with 1,2 intercompartmental supraprepectoral artery (1,2 ICSRA) vascularised graft. *Singapore Med J.* 2011;52(9):658-61.
19. Guimberteau JC, Panconi B. Recalcitrant non-union of the scaphoid treated with a vascularized bone graft based on the ulnar artery. *J Bone Joint Surg.* 1990;72(1):88-97.
20. Mathoulin C, Brunelli F. Further experience with the index metacarpal vascularized bone graft. *J Hand Surg.* 1998;23(3):311-7.
21. Mathoulin C, Haerle M. Vascularized bone graft from the palmar carpal artery for treatment of scaphoid nonunion. *J Hand Surg.* 1998;23(3):318-23.
22. Doi K, Oda T, Soo-Heong T, Nanda V. Free vascularized bone graft for nonunion of the scaphoid. *J Hand Surg.* 2000;25(3):507-19.
23. Yuceturk A, Isiklar ZU, Tuncay C, Tandogan R. Treatment of scaphoid nonunions with a vascularized bone graft based on the first dorsal metacarpal artery. *J Hand Surg.* 1997;22(3):425-7.
24. Waters PM, Stewart SL. Surgical treatment of nonunion and avascular necrosis of the proximal part of the scaphoid in adolescents. *J Bone Joint Surg.* 2002;84(6):915-20.
25. Gabl M, Reinhart C, Lutz M, Bodner G, Rudisch A, Hussl H, Pechlaner S. Vascularized bone graft from the iliac crest for the treatment of nonunion of the proximal part of the scaphoid with an avascular fragment. *J Bone Joint Surg.* 1999;81(10):1414-28.
26. Russe O. Fracture of the carpal navicular. Diagnosis, non-operative treatment, and operative treatment. *J Bone Joint Surg.* 1960;42A:759-68.
27. Barton NJ. Experience with scaphoid grafting. *J Hand Surg.* 1997;22(2):153-60.
28. Green DP. The effect of avascular necrosis on Russe bone grafting for scaphoid nonunion. *J Hand Surg.* 1985;10(5):597-605.
29. Braga-Silva J, Peruchi FM, Moschen GM, Gehlen D, Padoin AV. A comparison of the use of distal radius vascularised bone graft and non-vascularised iliac crest bone graft in the treatment of non-union of scaphoid fractures. *J Hand Surg.* 2008;33(5):636-40.
30. Panchal A, Kubiak EN, Keshner M, Fulkerson E, Paksima N. Comparison of fixation methods for scaphoid nonunions: a biomechanical model. *Bulletin of the NYU hospital for joint diseases.* 2007;65(4):271-5.
31. Aro HT, Chao EY. Bone healing patterns affected by loading, fracture fragment stability, fracture type and fracture site compression. *Clin Orthop Relat Res.* 1993;293:8-17.
32. Dodds SD, Panjabi MM, Slade JF. Screw fixation of scaphoid fractures: a biomechanical assessment of screw length and screw augmentation. *J Hand Surg Am.* 2006;31(3):405-13.