

ORIGINAL RESEARCH

Medicine Science 2019;8(3):644-50

Investigation of biochemical and histopathological effects of tarantula cubensis D6 on lung tissue in cecal ligation and puncture-induced polymicrobial sepsis model in rats**Ayhan Tanyeli¹, Ersen Eraslan², Mustafa Can Guler¹, Saime Ozbek Sebin¹, Demet Celebi³,
Fatma Betul Ozgeris⁴, Erdem Toktay⁵**¹Ataturk University, Faculty of Medicine, Department of Physiology, Erzurum, Turkey.²Bozok University, Faculty of Medicine, Department of Physiology, Yozgat, Turkey.³Ataturk University Faculty of Veterinary Medicine, Department of Microbiology, Erzurum, Turkey.⁴Ataturk University Faculty of Health Sciences, Department of Nutrition and Dietetics, Erzurum, Turkey⁵Ataturk University, Faculty of Medicine, Department of Histology and Embryology, Erzurum, Turkey

Received 02 April 2019; Accepted 24 April 2019

Available online 25.06.2019 with doi:10.5455/medscience.2019.08.9045

Copyright © 2019 by authors and Medicine Science Publishing Inc.

Abstract

To investigate the protective effect of Tarantula Cubensis D6 (TCD) on inflammation and oxidative stress in rat cecal ligation and puncture (CLP) in modified polymicrobial sepsis model. Wistar albino rats were randomly divided into 4 groups: sham control group, sepsis (CLP) group, low dose TCD + CLP group, and high dose TCD + CLP group. Lung tissue samples of rats were prepared to determine levels of some cytokines related to inflammation, oxidant/antioxidant parameters apoptosis markers. In addition, lung, liver, renal, and heart tissue samples of rats were prepared to determine colony counts of *E. coli*. We showed that Tarantula cubensis D6 significantly reduced the increasing TNF- α , IL-1 β , IL-6, TOS, OSI levels in the CLP group compared to the sham control group, and causes an increase in the decreasing TAS value and significantly reduces caspase-3 and NF-KB expressions. We determined that while *E. coli* colony counts increased in organs such as lung, heart, liver, and kidney in the CLP group, it was decreased in TCD groups. TCD reduces polymicrobial sepsis-induced lung injury through antioxidant, antiapoptotic, and antioxidant effects.

Keywords: Inflammation, oxidative stress, apoptosis, tarantula cubensis D6, polymicrobial sepsis, *E.coli***Introduction**

Sepsis is a systemic response to life-threatening infection, and despite intensive treatment strategies, it is still one of the leading causes of morbidity and mortality in intensive care units. [1]. Pathogen-induced uncontrolled inflammation followed by immunodeficiency or immunosuppression is the underlying mechanism of sepsis [2]. Cecal ligation-puncture (CLP) with induced polymicrobial sepsis is the most commonly used model among researchers because it is very similar to sepsis in humans [3]. The lung is the first organ suffering from sepsis, and the inflammatory response plays a central role in the pathogenesis of acute lung injury [4]. Sepsis-induced lung injury results from the imbalances among proinflammatory cytokines released from necrotic tissues activated immunocytes and oxidant-antioxidant mechanisms [5]. Nuclear factor kappa B (NF- κ B) activation during sepsis leads to increased gene expression and proinflammatory

cytokines biosyntheses [6] such as tumor necrosis factor (TNF- α), interleukin-1 β (IL-1 β) and interleukin-6 (IL-6), contribute to the development of acute lung injury (ALI) [7]. Experimental and clinical studies have shown that anti-inflammatory and antioxidant agents may contribute to better treatment for sepsis [8]. Because, besides inflammation, production of free oxygen radicals (ROS) causes lung injury by DNA damage and protein denaturation. ROS can also initiate a systemic inflammatory response and induce severe ALI by activating various signaling pathways and inflammatory mediators [9,10]. Excessive ROS production during sepsis leads to the depletion of the antioxidant system [11,12]. For this reason, the inhibition of pathological events such as microbial invasion, systemic inflammation, and oxidative stress is the main target of sepsis treatment. We assessed whether treatment with Tarantula Cubensis D6 (TCD) could reduce ALI in CLP-induced polymicrobial sepsis-induced rats since inflammation and oxidative stress in sepsis-induced lung injury is a promising target for sepsis treatment.

*Corresponding Author: Ayhan Tanyeli, Ataturk University, Faculty of Medicine, Department of Physiology, Erzurum, Turkey
E-mail: ayhan.tanyeli@atauni.edu.tr

Tarantula Cubensis is a member of the Mygale genus, which consists of large, mouse-shaped, hairy tarantulas [13]. TCD was obtained by processing the whole spider according to the rules of "Pharmacopeia

Germanica” and diluting it with 96% alcohol (Anonymous Richter Pharma, Theranekron D6. http://www.richter-pharma.at/product-theranekron-d6_301.html.) In some studies, it has been determined that Tarantula Cubensis extract (TCE) has demercatif, regenerative, anti-inflammatory, and resorptive effects [14,15].

In this study, we examined the levels of TNF- α , IL-1 β , IL-6, NF- κ B, caspase 3, TAS, TOS, and OSI. The downregulated levels of these parameters in septic rats suggest that TCD has a beneficial effect on CLP-induced ALI. At the same time, *E. coli* colony counts, which increased in lung, heart, kidney, and liver tissues of the CLP group were decreased by TCD administration, and microbiologically suppressed the inflammation pathway.

Material and Methods

Ethics Committee Approvals and Centers where the Research Conducted

Ethical permission related to the study was obtained from the Atatürk University Experimental Animals Local Ethics Committee with decision number 69 on 06.30.2017. All the interventions in the study were carried out at Atatürk University Experimental Animal Production and Research Center in accordance with the protocol of the board. The rats were kept in a temperature range of 20-22 °C, 55% +/- 5% humidity, 12 hours light / dark period. The rats were fed ad libitum with regular tap water and standard pellet feed.

Experimental Animals and Experimental Design

In this study, 32 healthy male rats (220-250 gr) of the genus Wistar Albino were used. The rats were randomly divided into 4 groups. The formation of groups and the applications are as follows.

Group 1 (Sham control group, n=8): We reached the peritoneum with a 2 cm incision from the abdominal area of the rats, and they were closed with a suture without any procedure.

Group 2 (CLP group, n=8): The cecum was isolated by reaching the peritoneum with a 2 cm incision from the abdominal area of the rat, and the ileocecal valve was ligated up to 2 cm distal, then it was pierced by 18-gauge needle (4 holes), the cecum was put back the abdomen and abdomen was closed with 3.0 silk suture.

Group 3 (TCD30+CLP group, n=8): TCD was administered intraperitoneally in low dose (30 mcg) 30 minutes before the CLP model were administered the same procedures as used in group 2.

Group 4 (TCD60+CLP group, n=8): TCD was administered intraperitoneally in high dose (60 mcg) 30 minutes before the CLP model were administered the same procedures as used in group 2.

In the CLP groups (group 2, 3, 4), the abdominal region was washed with povidone-iodine after being shaved. Analgesic lidocaine solution was applied to the suture areas of the rats to remove the error margin that might be caused by pain stress. The rats were deprived of food postoperatively but had free access to water for 18 hours until they were sacrificed.

Collection and Storage of Tissue Samples

After 18 hours of CLP model, the rats were sacrificed by general overdose anesthesia, xylazine hydrochloride 10 mg/kg (Rompun®, Bayer, Istanbul, intraperitoneally), ketamine 60 mg/kg (Ketalar®,

Pfizer, Istanbul, intraperitoneally) and their heart, kidney, lung and liver tissues were removed. The tissues were cleaned with 0.9% saline. The drying was then gently performed with sterile sponges, and one of the lung tissue specimens was maintained in a 10% formaldehyde solution for histopathological treatment and the other at -80°C for biochemical analyses. Histopathological and biochemical examinations were performed in lung tissue, and microbiological examinations were performed in lung, heart, kidney, and liver tissues. *E. coli* counts were evaluated for microbiological examination.

Tissue homogenization (Determination of biochemical parameters)

Lung tissue was weighed at a weight of 100 mg and homogenized with 2 ml of phosphate buffer. Homogenized lung tissues were centrifuged at 5000 rpm and +4 [deg.] C. for 20 minutes, and the top located supernatants were carefully transferred to Eppendorf. Levels of TAS (Elabsience), TOS (Elabsience), OSI, and TNF- α (Catalog No: E-EL-R0019, Elabsience) were measured from supernatants using rat-specific ELISA kits. OSI; calculated as shown in the formula: $OSI = ([TOS, \text{mmol H}_2\text{O}_2 \text{ equivalent/L}] / [TAS, \text{mmol Trolox equivalent/L}] \times 10)$ [16]. Measurements were made according to their protocols.

Histopathological examination

The inflammatory and apoptotic properties of the groups were investigated immunohistopathological using antibodies of caspase-3 (Abcam), NF- κ B (Abcam), IL-1 β (Abcam) and IL-6 (Abcam). Tissue injury grades between the groups were determined by Hematoxylin-Eosin Dyes.

Hematoxylin-Eosin Staining Procedure

Lung tissue specimens left in formalin fixation for 72 hours were manually blocked by passage through alcohol, xylol, and paraffin series in a semi-automated tissue monitoring device. Following the blockage procedure, 5-micron sections were taken in the microtome device, and after a few preliminary treatments, hematoxylin and eosin staining were carried out for some time, and the preparations were closed with entellan. Prepared specimens were photographed under the microscope system of the Olympus brand that has photographic attachment [17].

Immunohistochemically Staining Procedure

Following the follow-up and blocking procedures, 5-micron sections were taken in positively charged slides, and they were stained in the fully automated Ventana BENCHMARK GX model immunohistochemically staining machine. Prepared specimens were photographed under the microscope system of the Olympus brand that has photographic attachment [17].

Microbiological Examination

For biopsy specimens taken under aseptic conditions, each tissue was homogenized in 2 ml BHI (Brain Heart Infusion) medium in sterile glass homogenizers. Homogenized tissue samples (lung, heart, kidney, and liver tissues) were standardized to 100 mg/ml. 0.1 ml of each sample was inoculated into the broth agar, Columbia blood agar, BHI blood agar, MacConcay agar, Chocolate agar and Sabouraud dextrose agar (at 30 ° C). All media were left at 37 ° C for 24-48 hours of incubation. Identification of bacteria in breeding cultures was made by standard microbiological methods and gram staining. [18].

Statistical Analysis

TAS, TOS, OSI, TNF- α results were analyzed using the IBM SPSS 20.0 package program. For statistical measurements, one-way ANOVA test followed by Tukey HSD test for multiple comparisons of groups. Data are presented as mean $\pm$ standard deviation (SD). A value of $p < 0.05$ was considered statistically significant.

GraphPad 5.0 Prism (La Jolla, CA) software was used for microbiological data analysis and graphical drawing. Data are presented as mean $\pm$ SD. Intergroup comparisons were analyzed by One-way ANOVA, followed by Tukey's post-hoc test. A value of $p < 0.001$ was considered statistically significant.

Results

Biochemical Analysis

The effects of TCD on TNF- α , TOS, TAS, and OSI levels in the CLP-induced lung injury model are shown in Figures 1 and 2 (a-c).

TNF- α Level Results

TNF- α levels were significantly increased in the CLP group statistically compared to the sham control group ($p < 0.05$), and TNF- α levels were decreased in TCD treated groups ($p < 0.05$, Figure 1).

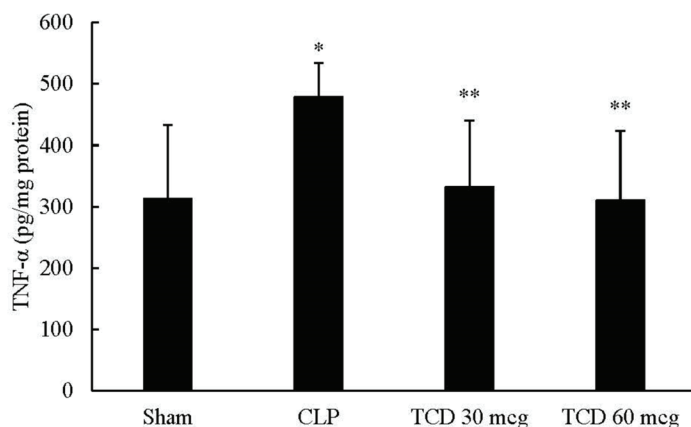

Figure 1. CLP group compared to the Sham group ($p < 0.05$), TCD treated groups against CLP group ($p < 0.05$)

Statistical analyses were performed with One-way ANOVA, and Tukey HSD test was used for multiple comparisons. Data were presented as mean $\pm$ Standard Deviation (SD) ($n = 8$).

Oxidant-antioxidant parameter results

In Figure 2 (a-c), TOS, TAS, and OSI levels are shown for each group. TOS and OSI levels increased statistically in the CLP group compared to the sham control group but decreased in the TCD group compared to the CLP group ($p < 0.05$). TAS levels were statistically decreased in the CLP group compared to the sham control group, whereas it was increased in the TCD treated groups compared to the CLP group ($p < 0.05$).

TCD administration significantly reduced CLP-induced lung injury dose-dependently with antioxidant and anti-inflammatory properties.

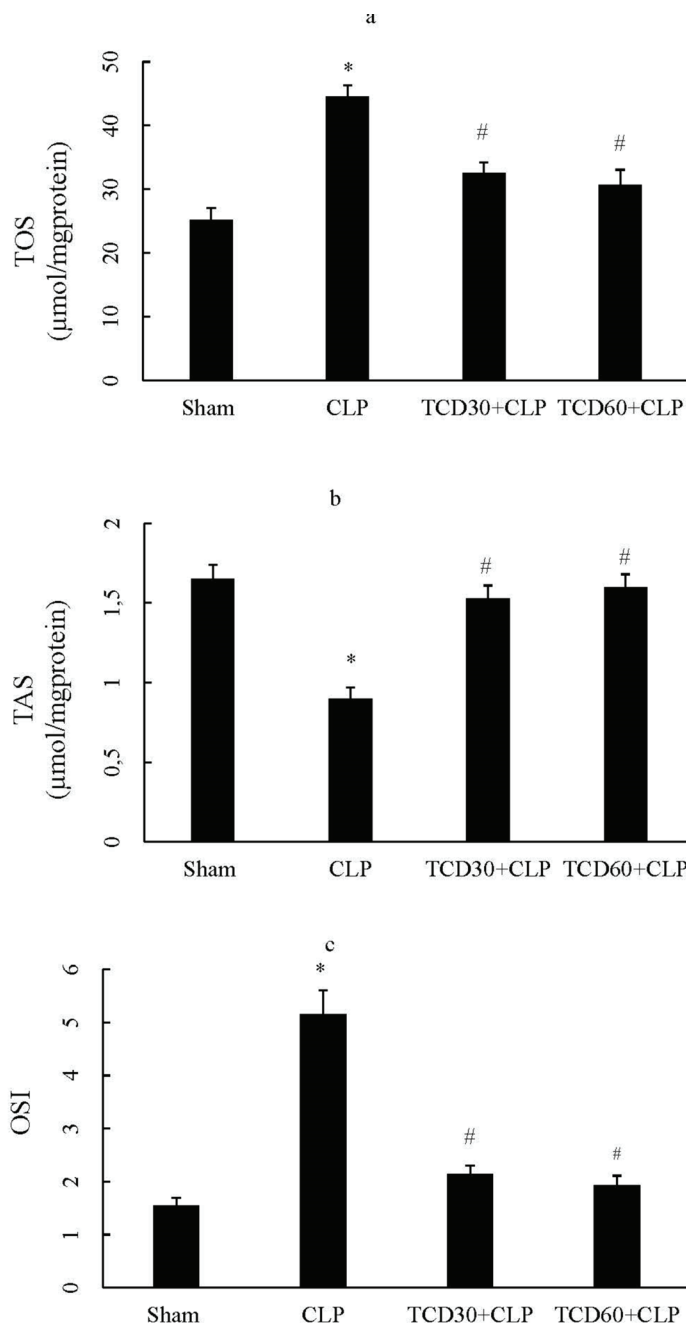

Figure 2 Shows TOS (a), TAS (b), OSI (c) levels. The * symbol represents a statistically significant difference compared to the sham control group, whereas the # symbol represents a statistically significant difference compared to the CLP group. A value of $p < 0.05$ was considered statistically significant

Histopathological Examination

Figure 3 shows the staining of the groups by the hematoxylin-eosin method. Figure 3 and table 1 show immunohistochemical staining and evaluation of caspase-3, NF- κ B, IL-1 β , and IL-6 in the study groups.

Hematoxylin-Eosin Staining Results

Histopathological examination of the sham group revealed that lung tissue was in normal healthy appearance, terminal and respiratory bronchioles, alveolar sacs and walls, lung parenchyma cells were healthy, and no pathological findings were found. Advanced edema areas and leukocyte infiltration in the group of sepsis (CLP) attract attention. Examination of the TCD30 + CLP group showed that the thickness of the alveolar walls decreased, but leukocyte infiltration

and edema areas appeared to be mildly present in the connective tissue areas surrounding some bronchioles. In the TCD60 + CLP group, no pathological condition similar to the sham group was observed (Figure 3).

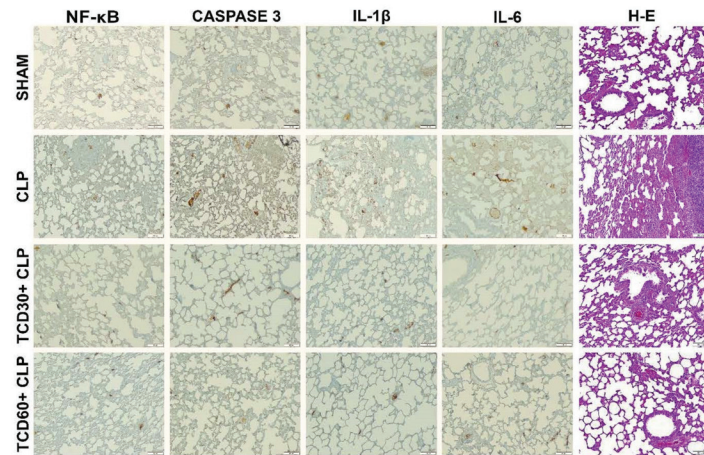

Figure 3. NF-κB, caspase-3, IL-1β, and IL-6 immunoprecipitations and hematoxylin-eosin staining results of Sham, CLP, TCD30 + CL, and TCD60 + CLP groups were shown

Immunohistochemistry results

In order to better understand the immunohistochemically evaluation results, NF-κB and Caspase-3, IL-1β, IL-6 immunopositivity were scored as: - (no), + (mild), ++ (moderate), +++ (severe) (Table 1).

Immunohistochemically staining with NF-κB IL-1β and IL-6 antibodies showed negative results in the Sham, TCD30 + CLP and TCD60 + CLP groups, while mild immunopositivity was observed in the CLP group. Immunohistochemically staining with Caspase-3 antibody showed negativity in Sham and TCD60 + CLP groups while mild immunopositivity was observed in TCD30 + CLP group and moderate in CLP group. (Table 1, Figure 3).

Microbiological Results

The breeding microorganism was identified as *Escherichia coli* (E. coli). E. coli levels were shown in all groups in lung, heart, kidney, and liver tissues, as shown in Figure 4.

Colony numbers according to groups in different tissues

Figure 4 shows E. Coli colony counts in heart, liver, kidney, and lung tissues. Heart tissue: Increased E. coli colony counts in the sepsis group were found to decrease in the high dose TCD treated group ($p < 0.001$). Very high level of statistical significance was found between high dose and low dose ($p < 0.001$). Liver tissue: Increased E. coli colony counts in the sepsis group were found to decrease in low and high dose TCD treated groups ($p < 0.001$). There was no statistically significant difference between high dose and low dose ($p > 0.05$). Kidney tissue: Increased E. coli colony counts in the sepsis group were found to decrease in low and high dose TCD treated groups ($p < 0.001$). A very high level of statistical significance was found between high dose and low dose ($p < 0.001$). Lung tissue: Increased E. coli colony counts in the sepsis group were found to decrease in low and high dose TCD treated groups ($p < 0.001$). A very high level of statistical significance was found between high dose and low dose ($p < 0.001$).

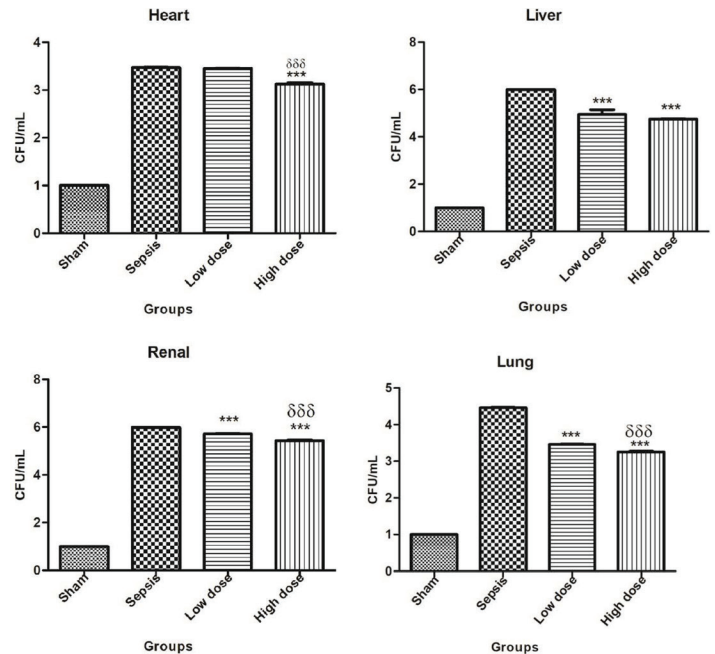

Figure 4. Number of E. coli colonies in Heart, Liver, Kidney, and Lung tissues. ***: according to the Sepsis group, *** $p < 0.001$, δδδ: according to the low dose group, δδδ $p < 0.001$

Table 1. Immunohistochemistry scoring table

Groups/ Parameters	NF-κB	Caspase-3	IL-1β	IL-6
Sham	-	-	-	-
CLP	+	++	+	+
TCD 30mcg	-	+	-	-
TCD 60mcg	-	-	-	-

NF-κB, Caspase-3, IL-1β, IL-6 immunopositive; -: No immunopositivity; +: Mild immunopositivity; ++: Moderate immunopositivity; +++: Severe immunopositivity

Discussion

Sepsis (the systemic inflammatory response to infection) is a significant public health threat to life in the 21st century, with increasing incidence and high mortality rate in intensive care units worldwide [19,20]. Excessive tissue damage or death is seen in approximately 30-50% of patients with sepsis [21]. The highest organ damage in sepsis is seen in the lungs, liver, kidney, heart, and intestine, although lungs are the most affected organs [22,23]. 50% of all sepsis cases begin with an infection in the lungs [24]. Acute lung injury, primarily adult respiratory distress syndrome, is a serious life-threatening medical condition characterized by extensive inflammation in the lungs, and it has a mortality rate as high as 30% [25]. The pathogenesis of ALI includes factors such as excessive and uncontrolled inflammatory response, oxidation/anti-oxidation imbalance [26].

Inflammation is the base of many acute inflammatory conditions, such as sepsis [27]. Sepsis is a severe systemic inflammation that results in inflammatory and immunological responses such as NF-κB pathway activation [28] and overproduction of pro-inflammatory cytokines such as IL-1, IL-6, and TNF-α [29]. It is the critical transcription regulator of inflammatory genes such as NF-κB, TNF-α, IL-1β, and IL-6. Activation of NF-κB may promote transcription of these pro-inflammatory genes,

may trigger the inflammation cascade and play an essential role in various inflammatory diseases [30-33]. Cytokines such as TNF- α , IL-1, and IL-6 lead to the activation of leukocytes and subsequently, to organ damage [34]. The inhibition of microbial invasion, systemic inflammation, and pathological events induced by oxidative stress is the primary goal of sepsis treatment [35]. ALI is a clinical issue that causes acute and excessive pulmonary inflammation and continues to cause high morbidity and mortality rates despite modern clinical practice [36,37]. For this reason, sepsis studies have focused on expanding anti-inflammatory strategies. In a study of cows with mastitis, it was determined that TCE improved the mastitis when the *Staphylococcus aureus* and *E. coli* were isolated at high doses [38]. Standard treatment was 5 days in hand-foot-mouth disease in cattle, while TCE lesions were corrected in 2 days. [39]. Colonel MK et al. showed that in cattle with blue tongue disease, TCE administration reduced leukocyte levels, oral lesions, and rectal body temperature after 24 hours, and all cattle were healed on the 10th day of the treatment [40]. In our study, reduction of TNF- α , IL-1 β , IL-6 levels, and NF- κ B immunopositivity in septic rats by TCD, suggesting that TCD alleviated CLP-induced ALI.

Increased ROS production leads to lipid peroxidation, DNA oxidative damage, lung damage with protein denaturation. ROS can also initiate systemic inflammatory responses, and activate various signaling pathways and inflammatory mediators, play an essential role in the pathogenesis of sepsis and induce severe ALI [9,10,41,42]. Oxidative damage is vital in the pathogenesis of sepsis and is thought to play a protective role against sepsis and complications of antioxidant therapy [43]. Increased TOS and OSI, which are markers of oxidative stress in the lung tissues of septic rats, have been reported [44]. It has been shown that TCE may reduce the damage by activating the antioxidant system in aflatoxin-induced liver injury in rats. [45]. In another study conducted on cows with Papillomatosis, application of TCE revealed that total antioxidant level increased and total oxidant level decreased at the end of the 15th day. [46]. We assessed oxidative stress in the lung tissue to investigate the possible mechanisms of the protective effect of TCD against CLP-induced ALI and observed oxidative stress decreased with TCD.

ROS plays a vital role as an inducer of cell death pathways involving apoptosis, anoikis, and autophagy [47]. Among these cell death pathways, apoptosis plays an essential role in the elimination of unnecessary cells and is induced by the activity of caspase family proteins [48]. Apoptosis is a form of programmed cell death, resulting in several interconnected intracellular caspase proteins [49,50]. Caspase-3 is the major protease of cascade reactions during apoptosis and plays a critical role in cell apoptosis [51]. Increased caspase-3 levels in septic rats have been demonstrated [52]. In a study on breast cancer cell culture, TCE induces death of cancer cells by inducing apoptosis [53]. It has been shown that apoptotic index increases with TCE in dogs with breast adenocarcinoma [54]. Although TCE kills cancer cells by increasing apoptosis to prevent the proliferation of cancer cells, in our study, TCE reduced the level of caspase-3 and reduced anti-apoptotic activity to the least extent of CLP-induced lung injury.

The most common microorganisms in the community are *Escherichia coli*, *Streptococcus pneumoniae*, and *Staphylococcus*

aureus, although the microorganisms are causing sepsis are variable depending on whether they originate from the hospital or out of the hospital [55]. The cecum is colonized by microorganisms. Usually, a large number of Gram-negative and Gram-positive bacteria, and cecum puncture causes the fecal material in the cecum to infiltrate into the peritoneal cavity and cause an excessive immune response formation by the microbe [56]. Since CLP, a murine model of bacterial peritonitis, is accepted as the “gold standard” animal model of sepsis [57-60], we used this model in the present study. In the present study, it was observed that *E. coli* was the microorganism that was cultured in lung, heart, kidney and liver tissues in the microbiological examination of the CLP sepsis model and *E. coli* levels were decreased in a dose-dependent manner in the low and high dose TCD groups compared to the CLP group.

To make effective changes in the clinical management of sepsis, the pathogenesis of septic organ damage should be better understood for the development of therapeutic strategies. Clearly observed in sepsis studies is that inflammation, oxidative stress, and apoptosis suppression can provide significant contributions to the treatment of sepsis. In our study, inflammation, oxidative stress, and apoptosis pathways are suppressed by TCD, and this promise hopes in the treatment of sepsis.

Conclusion

CLP-induced sepsis TCD provides protection against lung damage with its antioxidants, anti-inflammatory, and anti-apoptotic properties.

Acknowledgment

We would like to thank all participants for contributing in the present survey and also thanks to Kardelen Erdoğan and Yaylagülü Yaman, undergraduates of Atatürk University Nursing Faculty, for their effort, help and support during the experiment.

Conflict of interest

The authors declare that there are no conflicts of interest.

Financial Disclosure

All authors declare no financial support.

Ethical approval

This article contains studies with human participants, and This article does not contain any studies or animal participant performed by any of the authors.

Ayhan Tanyeli ORCID: 0000-0002-0095-0917

Ersen Eraslan ORCID: 0000-0003-2424-2269

Mustafa Can Guler ORCID: 0000-0001-8588-1035

Saima Ozbek Şebin ORCID: 0000-0002-1738-4800

Demet Celebi ORCID: 0000-0002-2355-0561

Fatma Betül Özgeris ORCID: 0000-0002-4568-5782

Erdem Toktay ORCID: 0000-0002-7447-6023

References

1. Dellinger RP, Levy MM, Rhodes A, Annane D, Gerlach H, Opal SM, et al. Surviving Sepsis Campaign: international guidelines for management of severe sepsis and septic shock, 2012. *Intensive care medicine*. 2013 Feb;39(2):165-228.
2. Vincent JL, Opal SM, Marshall JC, Tracey KJ. Sepsis definitions: time for change. *Lancet* (London, England). 2013 Mar 02;381(9868):774-5.
3. Brooks HF, Moss RF, Davies NA, Jalan R, Davies DC. Caecal ligation and puncture induced sepsis in the rat results in increased brain water content and perimicrovessel oedema. *Metabolic brain disease*. 2014 Sep;29(3):837-43.
4. Curley G, Hayes M, Laffey JG. Can ‘permissive’ hypercapnia modulate the severity of sepsis-induced ALI/ARDS? *Critical care* (London, England).

- 2011;15(2):212.
5. MacCallum NS, Evans TW. Epidemiology of acute lung injury. Current opinion in critical care. 2005 Feb;11(1):43-9.
6. Ang SF, Moochhala SM, MacAry PA, Bhatia M. Hydrogen sulfide and neurogenic inflammation in polymicrobial sepsis: involvement of substance P and ERK-NF-kappaB signaling. PloS one. 2011;6(9):e24535.
7. Li K, Yang J, Han X. Ketamine attenuates sepsis-induced acute lung injury via regulation of HMGB1-RAGE pathways. International immunopharmacology. 2016 May;34:114-28.
8. Babayigit H, Kucuk C, Sozuer E, Yazici C, Kose K, Akgun H. Protective effect of beta-glucan on lung injury after cecal ligation and puncture in rats. Intensive care medicine. 2005 Jun;31(6):865-70.
9. Pi J, Zhang Q, Fu J, Woods CG, Hou Y, Corkey BE, et al. ROS signaling, oxidative stress and Nrf2 in pancreatic beta-cell function. Toxicology and applied pharmacology. 2010 Apr 01;244(1):77-83.
10. Maritim AC, Sanders RA, Watkins JB, 3rd. Diabetes, oxidative stress, and antioxidants: a review. Journal of biochemical and molecular toxicology. 2003;17(1):24-38.
11. Schulte J, Struck J, Kohrle J, Muller B. Circulating levels of peroxiredoxin 4 as a novel biomarker of oxidative stress in patients with sepsis. Shock (Augusta, Ga). 2011 May;35(5):460-5.
12. Mishra V. Oxidative stress and role of antioxidant supplementation in critical illness. Clinical laboratory. 2007;53(3-4):199-209.
13. Richardson-Boedler C. The brown spider *Loxosceles laeta*: source of the remedy *Tarentula cubensis*? Homeopathy : the journal of the Faculty of Homeopathy. 2002 Jul;91(3):166-70.
14. Lotfollahzadeh S, Alizadeh MR, Mohri M, Mokhber Dezfouli MR. The therapeutic effect of *Tarentula cubensis* extract (TheraneKron(R)) in foot-and-mouth disease in cattle: a randomised trial in an endemic setting. Homeopathy : the journal of the Faculty of Homeopathy. 2012 Jul;101(3):159-64.
15. Dolapcioglu K, Dogruer G, Ozsoy S, Ergun Y, Ciftci S, Soyulu Karapinar O, et al. TheraneKron for treatment of endometriosis in a rat model compared with medroxyprogesterone acetate and leuprolide acetate. European journal of obstetrics, gynecology, and reproductive biology. 2013 Sep;170(1):206-10.
16. Erel O. A new automated colorimetric method for measuring total oxidant status. Clinical biochemistry. 2005 Dec;38(12):1103-11.
17. Aksak Karamese S, Toktay E, Unal D, Selli J, Karamese M, Malkoc I. The protective effects of beta-carotene against ischemia/reperfusion injury in rat ovarian tissue. Acta histochemica. 2015 Oct;117(8):790-7.
18. Tarık Sırça AÖ, Murat Kapan, Recep Tekin, Uğur Fırat, Osman Evliyaoğlu, Fatih Taşkesen. Bacterial translocation and inflammatory alterations in an experimental intestinal obstruction model in splenectomized rats. Turk J Surg. 2012;28 1-7.
19. Fleischmann C, Scherag A, Adhikari NK, Hartog CS, Tsaganos T, Schlattmann P, et al. Assessment of Global Incidence and Mortality of Hospital-treated Sepsis. Current Estimates and Limitations. American journal of respiratory and critical care medicine. 2016 Feb 1;193(3):259-72.
20. Stoller J, Halpin L, Weis M, Aplin B, Qu W, Georgescu C, et al. Epidemiology of severe sepsis: 2008-2012. Journal of critical care. 2016 Feb;31(1):58-62.
21. Schlichting D, McCollam JS. Recognizing and managing severe sepsis: a common and deadly threat. Southern medical journal. 2007 Jun;100(6):594-600.
22. Ranieri VM, Rubenfeld GD, Thompson BT, Ferguson ND, Caldwell E, Fan E, et al. Acute respiratory distress syndrome: the Berlin Definition. Jama. 2012 Jun 20;307(23):2526-33.
23. Matthay MA, Ware LB, Zimmerman GA. The acute respiratory distress syndrome. The Journal of clinical investigation. 2012 Aug;122(8):2731-40.
24. Angus DC, van der Poll T. Severe sepsis and septic shock. The New England journal of medicine. 2013 Nov 21;369(21):2063.
25. Wheeler AP, Bernard GR, Thompson BT, Schoenfeld D, Wiedemann HP, deBoisblanc B, et al. Pulmonary-artery versus central venous catheter to guide treatment of acute lung injury. The New England journal of medicine. 2006 May 25;354(21):2213-24.
26. Hotchkiss RS, Coopersmith CM, McDunn JE, Ferguson TA. The sepsis seesaw: tilting toward immunosuppression. Nature medicine. 2009 May;15(5):496-7.
27. Gorbunov NV, Garrison BR, McDaniel DP, Zhai M, Liao PJ, Nurmamet D, et al. Adaptive redox response of mesenchymal stromal cells to stimulation with lipopolysaccharide inflammagen: mechanisms of remodeling of tissue barriers in sepsis. Oxidative medicine and cellular longevity. 2013;2013:186795.
28. Fan HY, Qi D, Yu C, Zhao F, Liu T, Zhang ZK, et al. Paeonol protects endotoxin-induced acute kidney injury: potential mechanism of inhibiting TLR4-NF-kappaB signal pathway. Oncotarget. 2016 Jun 28;7(26):39497-510.
29. Gerin F, Sener U, Erman H, Yilmaz A, Aydin B, Armutcu F, et al. The Effects of Quercetin on Acute Lung Injury and Biomarkers of Inflammation and Oxidative Stress in the Rat Model of Sepsis. Inflammation. 2016 Apr;39(2):700-5.
30. Alter P, Rupp H, Maisch B. Activated nuclear transcription factor kappaB in patients with myocarditis and dilated cardiomyopathy--relation to inflammation and cardiac function. Biochem Biophys Res Commun. 2006 Jan 06;339(1):180-7.
31. Zhang D, Cai Y, Chen M, Gao L, Shen Y, Huang Z. OGT-mediated O-GlcNAcylation promotes NF-kappaB activation and inflammation in acute pancreatitis. Inflammation research : official journal of the European Histamine Research Society [et al]. 2015 Dec;64(12):943-52.
32. Zhang K, Jiao XF, Li JX, Wang XW. Rhein inhibits lipopolysaccharide-induced intestinal injury during sepsis by blocking the toll-like receptor 4 nuclear factor-kappaB pathway. Molecular medicine reports. 2015 Sep;12(3):4415-21.
33. Yu C, Qi D, Sun JF, Li P, Fan HY. Rhein prevents endotoxin-induced acute kidney injury by inhibiting NF-kappaB activities. Scientific reports. 2015 Jul 07;5:11822.
34. Zhao H, Liu Z, Shen H, Jin S, Zhang S. Glycyrrhizic acid pretreatment prevents sepsis-induced acute kidney injury via suppressing inflammation, apoptosis and oxidative stress. European journal of pharmacology. 2016 Jun 15;781:92-9.
35. Dellinger RP, Levy MM, Rhodes A, Annane D, Gerlach H, Opal SM, et al. Surviving sepsis campaign: international guidelines for management of severe sepsis and septic shock: 2012. Critical care medicine. 2013 Feb;41(2):580-637.
36. Schouten LR, Schultz MJ, van Kaam AH, Juffermans NP, Bos AP, Wosten-van Asperen RM. Association between Maturation and Aging and Pulmonary Responses in Animal Models of Lung Injury: A Systematic Review. Anesthesiology. 2015 Aug;123(2):389-408.
37. Villar J, Sulemanji D, Kacmarek RM. The acute respiratory distress syndrome: incidence and mortality, has it changed? Current opinion in critical care. 2014 Feb;20(1):3-9.
38. GÜRBULAK K, Akcay A, GÜMÜŞSOY KS, Sıst B, Steiner S, Abay M, et al. Investigation of the efficacy of *Tarantula cubensis* extract (TheraneKron

- D6) in the treatment of subclinical and clinical mastitis in dairy cows. Turkish Journal of Veterinary and Animal Sciences. 2014;38(6):712-8.
39. Duz E, Icen H, Arserim NB, Cakmak F, Bakir B, Uysal E. Comparison of classic, Theranekron and classic-plus Theranekron treatment on the foot and mouth disease lesions in cattle in Van, Diyarbakir and Ankara Regions in Turkey. Journal of Animal and Veterinary Advances. 2012;11(18):3258-61.
 40. Albay MK, Şahinduran Ş, Kale M, Karakurum MÇ, Sezer K. Influence of *Tarantula cubensis* extract on the treatment of the oral lesions in cattle with bluetongue disease. 2010.
 41. Goode HF, Webster NR. Free radicals and antioxidants in sepsis. Critical care medicine. 1993 Nov;21(11):1770-6.
 42. Nguyen HB, Rivers EP, Abrahamian FM, Moran GJ, Abraham E, Trzeciak S, et al. Severe sepsis and septic shock: review of the literature and emergency department management guidelines. Annals of emergency medicine. 2006 Jul;48(1):28-54.
 43. Goode HF, Webster NR. Free-Radicals and Antioxidants in Sepsis. Crit Care Med. 1993 Nov;21(11):1770-6.
 44. Zhai Y, Zhou X, Dai Q, Fan Y, Huang X. Hydrogen-rich saline ameliorates lung injury associated with cecal ligation and puncture-induced sepsis in rats. Experimental and molecular pathology. 2015 Apr;98(2):268-76.
 45. Karabacak M, Eraslan G, Kanbur M, Sarıca ZS. Effects of *Tarantula cubensis* D6 on aflatoxin-induced injury in biochemical parameters in rats. Homeopathy : the journal of the Faculty of Homeopathy. 2015;104(3):205-10.
 46. Paksoy Z, Güleşi N, Kandemir FM, Dinçel GÇ. Effectiveness of levamisole and *tarantula cubensis* extract in the treatment of teat Papillomatosis of cows. Indian Journal of Animal Research. 2015;49(5):704-8.
 47. Zhang Y, Ren J. Targeting autophagy for the therapeutic application of histone deacetylase inhibitors in ischemia/reperfusion heart injury. Circulation. 2014 Mar 11;129(10):1088-91.
 48. Denault JB, Eckelman BP, Shin H, Pop C, Salvesen GS. Caspase 3 attenuates XIAP (X-linked inhibitor of apoptosis protein)-mediated inhibition of caspase 9. The Biochemical journal. 2007 Jul 1;405(1):11-9.
 49. Martin SJ, Green DR. Protease activation during apoptosis: death by a thousand cuts? Cell. 1995 Aug 11;82(3):349-52.
 50. Salvesen GS, Dixit VM. Caspases: intracellular signaling by proteolysis. Cell. 1997 Nov 14;91(4):443-6.
 51. Torkin R, Lavoie JF, Kaplan DR, Yeger H. Induction of caspase-dependent, p53-mediated apoptosis by apigenin in human neuroblastoma. Molecular cancer therapeutics. 2005 Jan;4(1):1-11.
 52. Tsao CM, Jhang JG, Chen SJ, Ka SM, Wu TC, Liaw WJ, et al. Adjuvant potential of selegiline in attenuating organ dysfunction in septic rats with peritonitis. PloS one. 2014;9(9):e108455.
 53. ER A, Corum O, Corum D, Hitit M, Donmez H, Guzeloglu A. Alcoholic extract of *Tarantula cubensis* induces apoptosis in MCF-7 cell line. Biomedical Research (0970-938X). 2017;28(8).
 54. Gultiken N, Guvenç T, Kaya D, Agaoglu AR, Ay SS, Kucukaslan I, et al. *Tarantula cubensis* extract alters the degree of apoptosis and mitosis in canine mammary adenocarcinomas. Journal of veterinary science. 2015;16(2):213-9.
 55. Polat G, Ugan RA, Cadirci E, Halici Z. Sepsis and Septic Shock: Current Treatment Strategies and New Approaches. The Eurasian journal of medicine. 2017 Feb;49(1):53-8.
 56. Toscano MG, Ganea D, Gamero AM. Cecal ligation puncture procedure. Journal of visualized experiments : JoVE. 2011 May 07(51).
 57. Fink MP. Animal models of sepsis and its complications. Kidney international. 2008 Oct;74(8):991-3.
 58. Remick DG, Newcomb DE, Bolgos GL, Call DR. Comparison of the mortality and inflammatory response of two models of sepsis: lipopolysaccharide vs. cecal ligation and puncture. Shock (Augusta, Ga). 2000 Feb;13(2):110-6.
 59. Rittirsch D, Hoesel LM, Ward PA. The disconnect between animal models of sepsis and human sepsis. Journal of leukocyte biology. 2007 Jan;81(1):137-43.
 60. Deng D, Li X, Liu C, Zhai Z, Li B, Kuang M, et al. Systematic investigation on the turning point of over-inflammation to immunosuppression in CLP mice model and their characteristics. International immunopharmacology. 2017 Jan;42:49-58.